KLINIKA OCZNA 2024, 126, 1: 15-22 Received: 15.10.2022 Accepted: 22.10.2023



# Implantation of supplemental multifocal intraocular lens in the ciliary sulcus in the surgical treatment of cataract

Barbara Śmigielska, Tomasz Gałecki, Wojciech Kołodziejczyk, Jakub Dudziński, Agnieszka Piwowarczyk, Jacek Paweł Szaflik

Department of Ophthalmology, Medical University of Warsaw, Independent Public Clinical Ophthalmology Hospital in Warsaw, Poland

# **ABSTRACT**

**Aim of study:** Evaluation of the efficacy and safety of surgical treatment of cataract with simultaneous implantation of monofocal lens in the capsular bag and multifocal REVERSO lens in the ciliary sulcus..

Material and methods: The prospective research project was conducted between November 2014 and January 2020. The study included a total of 80 patients (160 eyes) who were randomly assigned to the Reverso group (RG) or the control group (CG). All patients underwent bilateral cataract surgery performed by a single experienced surgeon. A monofocal intraocular lens was implanted in the capsular bag. In the Reverso group, a supplemental REVERSO lens was implanted in the ciliary sulcus. The postoperative follow-up period was six months.

Results: Three months postoperatively, patients in both groups achieved good monocular and very good binocular uncorrected distance visual acuity (RG: V = 0.97 vs. CG: V = 0.92). Uncorrected near visual acuity was significantly better in the Reverso group compared to the control group, both monocularly

and binocularly (RG: V = 0.5 vs. CG: V = 1.09). Postoperative contrast sensitivity was found to be significantly superior in the control group. No statistically significant differences were observed in the occurrence of postoperative optical aberrations. High levels of satisfaction with vision quality were noted in both groups, with significantly greater spectacle independence in the Reverso group. No correlation was found between group assignment (RG or CG) and the presence of pigment deposits in the anterior chamber, intraocular pressure or flaremetry results. The incidence of minor complications was higher and the duration of surgical procedure longer in the Reverso group, but with no effect on the final quality of vision.

**Conclusions:** The use of removable REVERSO lens in the surgical treatment of cataract is an effective and safe solution for patients with high visual requirements who expect to achieve postoperative independence from spectacle correction.

**KEY WORDS:** cataract, supplemental multifocal intraocular lenses, piggyback, presbyopia.

# INTRODUCTION

Cataract surgery is currently the most frequently performed surgical procedure globally [1]. As human lifespans increase, so do their expectations for the quality of vision [2]. The pursuit of modern solutions in intraocular lens technology is consistently ongoing. A wide range of implants are now available to correct refractive errors and presbyopia [3]. Most of them are designed for intracapsular implantation, which is considered the standard of care [4]. However, an increasing number of IOLs designed for implantation in the ciliary sulcus are also being introduced to the market. They are most commonly used for the correction of postoperative residual refractive errors [4, 5], but also find application in the treatment of postoperative presbyopia [7, 8], adverse photic phenomena [9, 10], high

astigmatism secondary to penetrating corneal transplant surgery [11, 12], as an optical aid in the treatment of age-related macular degeneration [13], and recently even in the management of diabetic retinopathy [14]. Furthermore, they have been successfully employed in children as part of the surgical treatment of congenital and juvenile cataracts [15, 16], as well as in refractive surgery, where a suitable type of implant is placed in the sulcus in the phakic eye [17].

Presbyopia-correcting IOLs, including multifocal refractive, diffractive, refractive-diffractive, with extended depth-of-field, trifocal, and quadrifocal types, are routinely implanted in the capsular bag. However, because of their specific structure, which may contribute to the occurrence of adverse photic phenomena, surgeons must adhere to quite stringent patient

# CORRESPONDING AUTHOR

Barbara Śmigielska, Department of Ophthalmology, Medical University of Warsaw, Independent Public Clinical Ophthalmology Hospital in Warsaw, 24/26 Marszalkowska St., 03-576 Warsaw, Poland, e-mail: bn.smigielska@gmail.com

eligibility assessment criteria [5]. This is particularly relevant considering that, in the event of complications (residual refractive defects, intolerance of halo and glare symptoms, impaired contrast sensitivity, or lack of neuroadaptation) replacing the implant poses the risk of serious complications including posterior capsular rupture and retinal detachment, and, ultimately, the risk of failing to meet patient expectations regarding visual quality [18]. Consequently, multifocal implants intended for placement in the ciliary sulcus, referred to as supplemental intraocular lenses (sIOLs), piggyback, or add-on IOLs, emerge as an interesting treatment option for presbyopia. The alternative implantation site of the IOL enables easy removal or replacement when necessary. As a result, it becomes possible to broaden the eligibility criteria, thereby making this treatment modality accessible to a wider population of patients. In light of the considerations above, the subject of this study was to evaluate the efficacy and safety of simultaneous implantation of a monofocal intraocular lens and a piggyback multifocal REVERSO lens in the ciliary sulcus in the surgical treatment of cataract.

#### MATERIAL AND METHODS

The prospective research project was conducted between November 2014 and January 2020 at the Department of Ophthalmology, Faculty of Medicine, Medical University of Warsaw (Poland). To be considered eligible for study participation, patients had to meet four inclusion criteria, including uncomplicated bilateral cataract, age range between 35 and 85 years, motivation to undergo the proposed method of visual correction, and voluntary consent to participate in the clinical trial. First, patient history was collected, encompassing ophthalmological and general medical conditions, and social background. This was followed by a basic ophthalmic examination and additional preoperative tests including corneal topography, assessment of corneal endothelial cell density, optical coherence tomography (OCT) of the anterior segment, and ocular ultrasound (in cases where fundus examination was difficult). Additionally, macular OCT examination was conducted (when ophthalmoscopy image quality was poor and degenerative changes were suspected) along with biometric evaluation. The exclusion criteria encompassed:

- 1. Refractive errors and ocular anatomical characteristics: irregular or regular astigmatism > 1.3 Dcyl; high myopia (ocular axial length > 27.0 mm); high hyperopia (ocular axial length < 20.0 mm); shallow anterior chamber (defined as < 2.2 mm).
- 2. Diseases of the posterior pole of the eye: age-related macular degeneration, diabetic and/or hypertensive retinopathy, and glaucoma (relative criterion only in patients with documented advanced changes in optic nerve disc and visual field defects along with severe dry eye syndrome as a complication of long-term local pharmacotherapy for glaucoma).
- 3. Other ophthalmic conditions: weakness of the ligamentous apparatus (e.g. in pseudoexfoliation syndrome, past injury); reduced corneal endothelial cell count (defined as < 1000 cells/mm³) or known corneal dystrophy; changes

associated with a history of uveitis, synechiae of the iris; pigment dispersion syndrome leading to glaucoma or elevated intraocular pressure; eyelid abnormalities affecting the quality of vision (ptosis obscuring the visual axis, papillary abnormalities compressing the cornea and inducing variable astigmatism, ectropion); dry eye syndrome (a relative criterion; only when symptoms had a significant adverse effect on daily life and quality of vision).

- 4. Ophthalmic surgery: history of corneal refractive procedures
- 5. Social background: patients working in poor lighting conditions; patients who regularly or professionally operate vehicles during night-time hours; patients with potentially unrealistic expectations regarding the proposed treatment, or high visual requirements, lacking adequate motivation and unwilling to accept the compromises associated with the suggested correction method.

Originally, a total of 83 patients (166 eyes) were found to be eligible for study participation. Ultimately, the statistical analysis included 80 patients (160 eyes). Excluded were cases with incomplete data due to missed follow-up appointments on scheduled dates and instances where the patient did not proceed with surgery on the other eye due to health issues (such as newly diagnosed cancer) or personal reasons (patient decision). Eligible patients who provided their voluntary consent and signed a consent form after receiving detailed information about the study, were randomly assigned to either of two groups: the study group, referred to as the Reverso group (GR), or the control group (CG). They subsequently underwent uncomplicated cataract surgery on both eyes, with approximately one-month interval between the procedures. All procedures were performed by a single experienced surgeon. After cataract removal, patients in both groups were implanted with acrylic monofocal posterior chamber IOLs from Alcon (AcrySof IOL, model SA60AT). Patients in the Reverso group were additionally implanted with piggyback multifocal IOLs (REVERSO) from the French manufacturer Cristalens.

### **REVERSO IOL**

REVERSO, the implant used in the study, is a one-piece, spherical multifocal intraocular lens made of hydrophilic acrylic, designed for implantation in the ciliary sulcus in pseudophakic patients. It has a convex anterior face and concave diffractive posterior face with step apodization of 3.0 mm to 4.5 mm. The optical diameter and total length of the IOL is 6.5 mm and 13.8 mm, respectively. The edges of the optical part around the perimeter and the open-loop haptic parts are rounded, minimizing trauma to surrounding structures (Figure 1).

The standard dioptric power for distance vision is  $0.00 \,\mathrm{D}$ , with  $+3.00 \,\mathrm{D}$  addition for near vision. The dioptric power for distance may range from  $-3.00 \,\mathrm{Dsph}$  to  $+3.00 \,\mathrm{Dsph}$  (in  $0.5 \,\mathrm{increments}$ ). The refractive index of the lens is 1.46. Light distribution is conditioned by pupil width, so that the superimposed addition does not impair distance vision. In photopic

conditions, light distribution is 50% for distance and 50% for near, while in mesopic conditions it is 65% and 35% for distance and near, respectively, with the aim of minimizing halo effects. Based on the manufacturer's specifications, the REVERSO lens does not cause any additional spherical aberrations. It may be implanted using a single-use injector with the recommended incision size of 1.8 to 2.2 mm [19].

The study participants were followed up for approximately six months after surgery. Follow-up assessment of individual eyes performed at one and three months postoperatively consisted of automatic refractometry and keratometry, visual acuity testing (using Snellen charts): uncorrected and best corrected for distance and near vision, biomicroscopic evaluation of the anterior and posterior eye segments, and measurement of intraocular pressure. Uncorrected and best corrected distance and near visual acuity was evaluated bilaterally at one and three months after surgery on the second eye. At the six-month followup visit, patient assessment consisted of binocular contrast sensitivity testing, spherical aberration testing, flaremetry, and a questionnaire test to determine patient satisfaction with the quality of vision and their reliance on spectacle correction.

# Statistical analysis

Statistical analysis was conducted using IBM SPSS software. The normality of distribution was evaluated with the Shapiro-Wilk test (samples with n < 100), while also considering the values of skewness and kurtosis. The difference in quantitative variables for the two groups was analysed with the parametric Student's t test, assuming normality of distribution. For the variables that did not exhibit a normal distribution according to the Shapiro-Wilk (or Kolomogrov-Smirnov) test, skewness was determined. Where the absolute value of skewness was less than 2 for a variable, a normal distribution approximation was applied, and parametric tests were selected for analysis. When comparing two quantitative variables that did not display a normal distribution and had a skewness of more than 2, non-parametric Mann-Whitney U tests were employed. A significance level of  $\alpha = 0.05$  was adopted for analysis.

Table I. Demographics of patients in the Reverso group and in the control group

Parameter	Reverso group (n = 48)	Control group (n = 32)	р
Age (years)	M = 65.4	M = 69.6	0.052
Men	37.5%	28.1%	0.385
Women	62.5%	71.9%	
Higher education	56.3%	43.8%	0.321
Secondary education	35.4%	37.5%	
Primary education	8.3%	18.8%	

M — mean, p — probability value

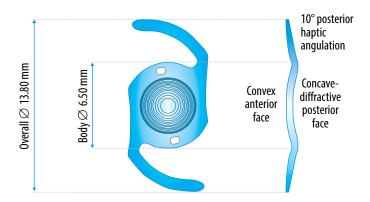

Figure 1. Design of the REVERSO multifocal piggyback lens (courtesy of CRISTALENS INDUSTRIE)

# Ethical standards

The research project adhered to the principles outlined in the Declaration of Helsinki and received approval from the Bioethics Committee of the Medical University of Warsaw (Approval No. KB/151/2015). Every eligible patient, upon receiving detailed information about the study, signed a voluntary informed consent form to participate.

# **RESULTS**

# Preoperative characteristics of study groups

The analysis found that both the Reverso group and the control group were statistically comparable in terms of the sociodemographic characteristics examined (Table I). There were no significant differences in age (p = 0.054) or sex distribution (p = 0.385) between the groups. Furthermore, there were no significant differences in educational background (p = 0.321).

The groups were also comparable in terms of preoperative ocular anatomical characteristics (Table II) and concomitant ophthalmic pathologies (Table III).

Table II. Comparison of visual parameters in the Reverso group and in the control group

	Reverso group (n = 96)		Contro ( <i>n</i> =	p	
	M SD		M	SD	
AL	23.42	0.76	23.33	0.85	0.487
CECs	2503.21	300.16	2546.05	266.25	0.357
ACD	3.19	0.36	3.15	0.36	0.424
AST. ORBS.	-0.54	0.25	-0.60	0.29	0.139
CYL	-0.52	0.25	-0.57	0.30	0.305
IOP	13.55	2.20	13.69	2.16	0.708
ССТ	549.90	32.75	549.80	38.52	0.986

M – mean; SD – standard deviation; p – probability value; AL – axial length; CECs – number of comeal endothelial cells before surgery; ACD – anterior chamber depth; AST. ORBS. – degree of astigmatism assessed by ORBScan topography; CYL – degree of astigmatism assessed by keratometry; IOP – intraocular pressure; CCT – central corneal thickness

# Assessment of treatment efficacy

# Visual acuity

There were no significant statistical differences in uncorrected distance visual acuity (UDVA) between the groups (Table IV). In both groups, at three months of follow-up, good

**Table III.** Prevalence (%) of concomitant ophthalmic pathologies in the Reverso group and in the control group

Ophthalmic pathologies	Reverso group %	Control group %	р	
None	60.4	53.1	0.518	
Муоріа	10.4	9.4	0.999	
Hyperopia	20.8	37.5	0.102	
Glaucoma	6.3	3.1	0.646	

p - probability value

**Table IV.** Descriptive statistics for uncorrected distance visual acuity (UDVA) in the Reverso group and the control group at different measurement time points

Visual acuity	Re	verso gro	ир	Control group			
	M	Me	SD	M	Me	SD	
UDVA 1M	0.82	0.80	0.13	0.78	0.80	0.21	
UDVA ODS 1M	0.95	1.00	0.11	0.89	0.90	0.14	
UDVA 3M	0.79	0.80	0.16	0.78	0.80	0.23	
UDVA ODS 3M	0.97	1.00	0.11	0.92	1.00	0.19	

M-mean; Me-median; SD-standard deviation; 1M-at one month; ODS-binocularly; 3M-at three months

**Table V.** Descriptive statistics for best corrected visual acuity (BCVA) for distance in the Reverso group and the control group at different measurement time points

Visual acuity	Reverso group			Co	ntrol gro	ир
	M Me SD		SD	M	Me	SD
BCVA 1M	0.86	0.90	0.13	0.89	1.00	0.17
BCVA ODS 1M	0.95	1.00	0.10	0.94	1.00	0.09
BCVA 3M	0.93	1.00	0.11	0.92	1.00	0.11
BCVA ODS 3M	0.97	1.00	0.10	0.98	1.00	0.13

M – mean; Me – median; SD – standard deviation; 1M – at one month; ODS – binocularly; 3M – at three months

monocular UDVA (RG: V = 0.79 vs. CG: V = 0.78) and very good binocular UDVA (RG: V = 0.97 vs. CG: V = 0.92) were achieved. Best corrected distance visual acuity after three months was also comparable in both groups (RG: V = 0.97 vs. CG: V = 0.98) (Table V).

Best uncorrected near visual acuity was found to be significantly better in the Reverso group compared to the control group at all measurement time points, both monocularly and binocularly (UNVA 3M ODS RG: V = 0.5 vs. CG: V = 1.09). In the Reverso group, the patients could read almost the smallest print size (min. 0.75) one month postoperatively, while after three months, all of them were able to read the smallest print examined (Table VI).

### Contrast sensitivity

Contrast sensitivity was evaluated using the Functional Vision Analyzer (FVA), based on the Functional Acuity Contrast Test (F.A.C.T.). The test was performed binocularly in distance vision (simulated viewing distance of 6 m) under photopic conditions (85 cd/m²) and separately under mesopic conditions (3 cd/m²) with a glare of 1 lux. A statistically significant difference in contrast sensitivity was observed among patients in the control group compared to the Reverso group for the frequencies of 1.5, 3, 6, and 18 cpd (cycles per degree) under photopic conditions (Figure 4) and for the frequencies of 1.5 and 18 cpd under mesopic conditions (Figure 5). In mesopic conditions, the majority of patients experienced a slight decline in contrast sensitivity across various frequencies, except for 1.5 cpd and 3 cpd, where the results in the Reverso group remained unchanged.

### Spherical aberrations

Similar levels of aberrations (total HOAs) were detected in both groups (RG: M = 0.16 vs. CG: M = 0.16), Third, Fourth, Trefoil, COMA (RG: M = 0.08 vs. CG: M = 0.07), Tetrafoil,  $2^{nd}$  Astig and Spherical.

# Halo and glare

The subjective perception of adverse photic phenomena was shown to be significantly less frequent in the control group (p < 0.001) compared to the Reverso group (no halo and glare observed in the RG: 21.3% vs. CG: 90.6%) (Figure 2). In the Reverso group, the incidence of halo was significantly higher (57.4% vs. 3.1%;  $p \le 0.001$ ). Nevertheless, ultimately, there was

Table VI. Comparison of UNVA in the Reverso group and the control group at different measurement time points

Near visual	Reverso group			Control group				Statistics		
acuity	average rank	М	Me	SD	average rank	М	Me	SD	Z	p
UNVA 1M	50.09	0.50	0.50	0.03	122.19	0.98	1.00	0.26	-11.35	< 0.001
UNVA 1M ODS	25.59	0.51	0.50	0.26	62.31	0.98	1.00	0.23	-8.00	< 0.001
UNVA 3M	51.00	0.50	0.50	0.00	123.63	1.12	1.00	0.41	-11.37	< 0.001
UNVA 3M ODS	26.00	0.50	0.50	0.00	62.25	1.09	1.00	0.29	-7.97	< 0.001

M-mean; Me-median; SD-standard deviation; Z-Mann-Whitney U score; p-probability value

no significant difference between the groups in how the perception of adverse photic phenomena influenced the overall subjective quality of vision (p = 0.512). All patients in the control group (100%) reported that the presence of these adverse effects had no impact on their quality of vision, while in the Reverso group, nearly all (95.7%) stated the same.

# Patient satisfaction

No significant differences were found between the study groups in the subjective satisfaction of patients with the visual outcome of surgery (RG: M = 4.65; Me = 5.0; min. 3.0; max. 5.0; SD 0.6 vs. CG: M = 4.88; Me = 5.0; min. 4.0; max. 5.0; SD 0.34). Most patients rated their quality of vision after cataract surgery as very good (Figure 3).

Examination of the functional quality of vision based on the Visual Function Questionnaire (VF-14), which evaluates 14 vision-related daily activities, in the version without spectacle correction, revealed significantly higher ( $p \le 0.001$ ) results in the Reverso group (RG: M = 95.99; Me = 98.0; min. 75.0; max. 100.0; SD 5.59) compared to the control group (CG: M = 90.3; Me = 91.0; min. 75.0; max. 98.0; SD 5.65). However, no such difference between the groups was observed in questionnaire results in the version with spectacle correction (RG: M = 99.43 vs. CG: M = 99.88; p = 0.349).

# Dependence on spectacle correction

In the Reverso group, significantly more patients achieved complete spectacle independence (RG: 91.7% vs. CG: 3.3%). In the control group, incomplete spectacle independence (CG: 33.3% vs. RG: 0%) and no independence of spectacle correction (CG: 62.5% vs. RG: 8.3%) were noted.

# Assessment of treatment safety *Tonometry*

Significantly higher intraocular pressure was found in the control group (M = 13.82) compared to the Reverso group (M = 13.00) at three months postoperatively. However, in both groups, there was no trend to postoperative rise in intraocular pressure, with average measurements remaining within the lower limit of normal.

# Condition of anterior segment of the eye

No statistically significant differences were found between the groups in the occurrence of various anterior segment abnormalities. In most patients, it remained within the range of norm (RG: 66.0% vs. CG: 62.3%). In the remaining cases, fine pigment deposits were observed on the endothelium (RG: 6.8% vs. CG: 8,7%), on the iris (RG: 2.9% vs. CG: 1.4%), on the IOP (RG: 2.9% vs. CG: 5.8%); iris thinning (RG: 3.9% vs. CG: 7.2%); irregular pupil shape (RG: 3.9% vs. CG: 1.4%); mild early posterior capsule opacification (RG: 6.8% vs. CG: 11.6%). In the CG, postoperative corneal erosion with associated edema was noted in one patient. The complication subsequently resolved following standard postoperative treatment.

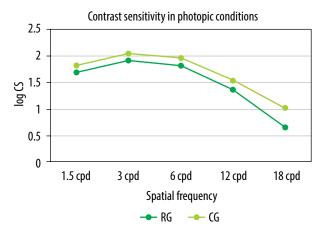

**Figure 2.** Mean contrast sensitivity in the Reverso group and in the control group examined bilaterally in photopic conditions (85 cd/m²)

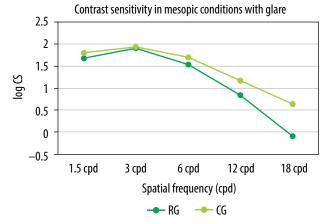

**Figure 3.** Mean contrast sensitivity in the Reverso group and in the control group examined bilaterally in mesopic conditions (3 cd/m²) with glare (1 lux)

# Flaremetry

No statistically significant differences were found in flaremetry results (p = 0.862) between the Reverso group (RG: M = 7.74; min. 2.1; max. 16.0; SD 3.99) and the control group (CG: M = 7.92; min. 3.4; max. 19.20; SD 3.49). The mean values of the inflammatory marker were within the normal range, i.e.  $\leq 10$  in both groups.

# Duration of surgical procedure

The duration of surgery was significantly longer in patients who were implanted an add-on REVERSO IOL (RG: M = 15.69 min) compared to single IOL implantation (CG: M = 10.15 min).

# **Complications**

No serious complications of treatment were observed. However, non-serious complications were significantly more prevalent (p < 0.001) in the Reverso group (RG: 30.3% vs. CG: 4.8%). There were five cases of elevated intraocular pressure on the first postoperative day, all successfully managed with conservative treatment (two in RG, three in CG). In addition, there was one case of increased inflammation with pupillary fibrin membrane, which resolved after intravenous steroid

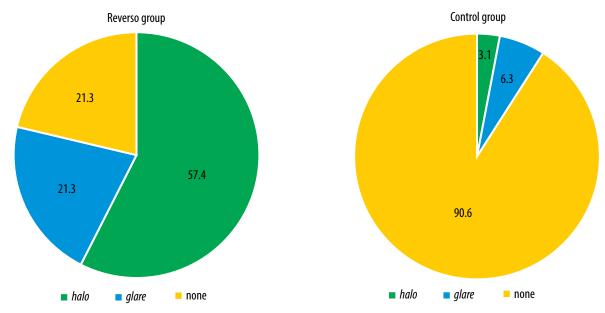

Figure 4. Frequency (%) of adverse photic phenomena reported in the Reverso group and in the control group

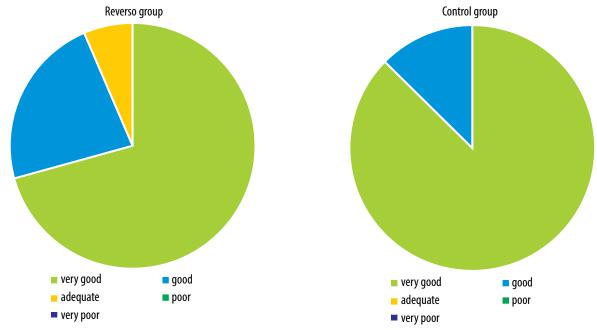

Figure 5. Subjective assessment of satisfaction with the quality of vision (%) after surgery in the Reverso group and in the control group

treatment (one in RG), and 11 cases of REVERSO IOL decentration (with no effect on the final quality of vision) and one case of recurrent IOL dislocation in front of the iris.

# **DISCUSSION**

Based on the findings presented, implantation of a supplemental multifocal REVERSO lens during cataract surgery can be regarded as a safe and satisfactory method for both the patient and the surgeon. The proposed solution resulted in very good binocular uncorrected visual acuity and high levels

of subjective patient satisfaction confirmed by very good VF-14 questionnaire results, which allows a reliable assessment of the visual functioning of patients on a daily basis. In the literature, the application of the REVERSO lens has thus far been documented exclusively by French researchers, led by the ophthalmologist Myriam Cassagne. In their study, the authors observed slightly weaker results at one month compared to those reported in this article for binocular UDVA (0.03 log-MAR), followed by slightly better results at one-year follow-up (0.011 logMAR). Furthermore, BCVA for distance at one

month (0.014 logMAR) was slightly superior to our results at one-month follow-up (0.03 logMAR), but comparable to our observations at three months (0.013 logMAR), with an additional improvement in BCVA achieved at one-year followup, reaching 0.008 logMAR [20]. In our study, most patients achieved very good binocular uncorrected near visual acuity at one-month follow-up. After three months, the results were excellent, with all patients being able to read the smallest print on the Snellen chart. Similar results were reported by Cassagne et al., who recorded the UNVA of 0.12 logMAR and 0.14 logMAR at one month and one year of follow-up, respectively. Reviewing the results obtained with other multifocal sIOLs, Gerten investigated the add-on multifocal IOL MS 714 PB from HumanOptics AG, achieving the UDVA of 0.02 logMAR and UNVA of 0.08 logMAR at three-month followup [21]. Schrecker achieved slightly better UDVA (0.00 log-MAR) and UNVA (0.10 logMAR) levels at one-year follow-up after implantation of the add-on IOL Diff-sPB (HumanOptics AG, Germany) [22]. In 2020, Palomino-Bautista studied the application of the trifocal IOL 1stQ AddOn (Medicontur) implanted in the sulcus in pseudophakic eye, achieving good results at six-month follow-up, with the UDVA of 0.03 logMAR and UNVA of 0.12 logMAR [23]. Clinical experience shows that time and patient motivation play an important role in the process of adaptation to new optical conditions. Considering that the literature reports usually concern multifocal sIOLs implanted in a secondary procedure, with the placement of an add-on IOL in the sulcus of a previously pseudophakic eye, it is important to recognize that outcomes achieved in a simultaneous procedure may be slightly less robust. This is due to the additional possibility of correcting the residual refractive error remaining after the first surgery during a secondary procedure. Contrast sensitivity outcomes observed in patients treated with the REVERSO lens were significantly lower compared to those determined in the study's control group, which is a characteristic feature of multifocal IOLs. Interestingly, poorer contrast sensitivity did not result in lower satisfaction with the quality of vision or functional vision, as assessed by questionnaire. It is important to note that as many as 91.7% of patients achieved complete spectacle independence, which confirms the efficacy of planned treatment. However, a direct comparison of contrast sensitivity outcomes reported in the literature is challenging due to inconsistencies in the methods used for examination. Currently, the CSV-1000, FVA, or Optec 6500 Vision Tester are the most popular testing instruments used in patient assessment [7, 24, 25]. However, the techniques available for conducting examinations are highly variable (simulations of distance and close-up vision, monocular and binocular assessment, evaluation under photopic and mesopic conditions with varying glare intensities) and arbitrarily selected, so comparing them across the studies is essentially unfeasible. In future clinical practice, it is important to establish a standardized

contrast sensitivity testing protocol. This will enable better validation of results and facilitate comparisons with findings from other researchers. When examining the occurrence of undesirable spherical aberrations and their subjective perception among patients with the REVERSO IOLs, a significant majority (95.7%) reported that the presence of halo and glare had no impact on their subjectively evaluated quality of vision. This outcome is satisfactory, especially considering that the presence of halo and glare can significantly reduce the level of patient satisfaction with visual quality. Verdonck et al. presented the outcomes of Sulcoflex IOL implantation at a five-year follow-up, with 80% of patients reporting adverse photic phenomena (with coexisting pigment deposits in the anterior eye) that led to uncomplicated removal of the add-on lenses in 41.94% of study participants [26]. Even though removal is not the originally planned stage of treatment, the possibility to safely explant the IOL from the sulcus in order to replace it or remove it altogether seems to be an important advantage in the treatment of presbyopia compared to the use of IOLs implanted in the capsular bag. The authors of this study found no persistent pathological alterations in the patients' intraocular pressure or chronically elevated inflammation. The minor complications observed had no adverse effect on the quality of vision, leading to a favorable assessment of the treatment by the study participants. Even though decentralization of supplemental IOLs resulting in impaired vision has been reported in the literature [7], we had no such experience in our study. The slightly longer surgery time is likely attributed to a learning curve; however, ultimately, the technique of supplemental IOL implantation in the sulcus is described as straightforward.

# **CONCLUSIONS**

The results of the six-month follow-up of patients treated by REVERSO lens implantation, as presented above, show that the procedure is effective and safe for both patients and operators. The potential reversibility of the treatment by removing the REVERSO implant, if necessary, represents a valuable advantage over multifocal lenses implanted in the capsular bag. Furthermore, the surgical technique, which remains within the basic skills of anterior eye surgeons, contributes to the growing interest in IOLs placed in the ciliary sulcus, and their increased use.

# **DISCLOSURES**

The authors declare no conflict of interest.

This research received no external funding.

This study was conducted following the principles of the Declaration of Helsinki, and approved by the Bioethics Committee of the Medical University of Warsaw (Approval No. KB/151/2015).

# References

- 1. Lamoureux EL, Fenwick E, Pesudovs K, Tan D. The impact of cataract surgery on quality of life. Curr Opin Ophthalmol 2011; 22: 19-27.
- 2. Lee CM, Afshari NA. The global state of cataract blindness. Curr Opin Ophthalmol 2017; 28: 98-103.
- Szaflik J, Izdebska J, Grabska-Liberek I, et al. Guidelines of the Polish Ophthalmological Society on refractive lens exchange. Klin Oczna 2022; 124: 179-188.
- Prokofyeva E, Wegener A, Zrenner E. Cataract prevalence and prevention in Europe: a literature review. Acta Ophthalmol 2013; 91: 395-405.
- Manzouri B, Dari M, Claoué C. Supplementary IOLs: Monofocal and Multifocal, Their Applications and Limitations. Asia Pac J Ophthalmol (Phila) 2017: 6: 358-363.
- Hill WE. Refractive enhancement with piggybacking intraocular lenses. W: Mastering Refractive IOLs; the Art and Science. Slack, Thorofare 2008; 792-793.
- Liekfeld A, Ehmer A, Schröter U. Visual function and reading speed after bilateral implantation of 2 types of diffractive multifocal intraocular lenses: Add-on versus capsular bag design. J Cataract Refract Surg 2015; 41: 2107-2114.
- 8. Gerten G, Kermani O, Schmiedt K, et al. Dual intraocular lens implantation: Monofocal lens in the bag and additional diffractive multifocal lens in the sulcus. J Cataract Refract Surg 2009; 35: 2136-2143.
- 9. Masket S, Fram NR. Pseudophakic negative dysphotopsia: Surgical management and new theory of etiology. J Cataract Refract Surg
- Makhotkina NY, Berendschot TT, Beckers HJ, Nuijts RM. Treatment of negative dysphotopsia with supplementary implantation of a sulcus-fixated intraocular lens. Graefes Arch Clin Exp Ophthalmol 2015; 253: 973-977.
- Park JC, Mundasad MV, Tole DM. Piggyback intraocular lens implant to correct severe refractive error after penetrating keratoplasty in pseudophakes. Br J Ophthalmol 2009: 93: 272.
- Paul RA, Chew HF, Singal N, et al. Piggyback intraocular lens implantation to correct myopic pseudophakic refractive error after penetrating keratoplasty. J Cataract Refract Surg 2004; 30: 821-825.
- 13. Instruction for use 1stQ AddOn® IOL. Dostępne na: https://www.1stq.de/en/intraocular-lens.
- 14. Chantarasorn Y, Kim EL, Thabsuwan K. Macular add-on intraocular lens successfully restores reading vision in eyes with end-stage diabetic macular disease. Retin Cases Brief Rep 2021; 15: 760-766.
- Boisvert C, Beverly DT, McClatchey SK. Theoretical strategy for choosing piggyback intraocular lens powers in young children. J AAPOS 2009; 13: 555-557.
- 16. Wilson ME, Peterseim MW, Englert JA et al. Pseudophakia and polypseudophakia in the first year of life. J AAPOS 2001; 5: 238-245.
- 17. Pineda R 2nd. Chauhan T. Phakic Intraocular Lenses and their Special Indications. J Ophthalmic Vis Res 2016: 11: 422-428.
- 18. El Awady HE, Ghanem AA. Secondary piggyback implantation versus IOL exchange for symptomatic pseudophakic residual ametropia. Graefes Arch Clin Exp Ophthalmol 2013; 251: 1861-1866.
- Technical Specifications, Cristalens, reverso, hydrophilic piggy-back lens. Available at: https://cristalens.fr/wp-content/up-loads/2015/10/REVERSO\_UK.pdf.
- 20. Cassagne M, Porterie M, Gauthier L et al. Primary sulcus implantation of a diffractive multifocal pseudophakic piggyback intraocular lens. J Cataract Refract Surg 2018; 44: 266-273.
- 21. Gerten G, Kermani O, Schmiedt K, et al. Dual intraocular lens implantation: Monofocal lens in the bag and additional diffractive multifocal lens in the sulcus. J Cataract Refract Surg 2009; 35: 2136-2143.
- 22. Schrecker J, Feith A, Langenbucher A. Comparison of additional pseudophakic multifocal lenses and multifocal intraocular lens in the capsular bag. Br J Ophthalmol 2014; 98: 915-919.
- 23. Palomino-Bautista C, Sánchez-Jean R, Carmona Gonzalez D, et al. Spectacle Independence for Pseudophakic Patients Experience with a Trifocal Supplementary Add-on Intraocular Lens. Clin Ophthalmol 2020; 14: 1043-1054.
- 24. Lubiński W, Gronkowska-Serafin J, Podborączyńska-Jodko K. Clinical outcomes after cataract surgery with implantation of the Tecnis ZMB00 multifocal intraocular lens. Med Sci Monit 2014; 20: 1220-1226.
- 25. Jędrzejczak-Młodziejewska J, Krawczyk A, Szaflik JP. Badanie wrażliwości na kontrast testerem wzroku Functional Vision Analyzer ™(FVA). Okulistyka 2010; 3: 60-64.
- 26. Verdonck T, Werner L, Ní Dhubhghaill S, Tassignon MJ. Clinical and Surgical Outcome of a Supplementary Multifocal Intraocular Lens Implanted with a Bag-In-the-Lens Intraocular Lens: 5-Year Follow-Up. Ophthalmic Res 2021; 64: 503-511.